

Figure 1: Comparison of Genotypes of T2DNmimic And GKFL rats on Chromosome 1.

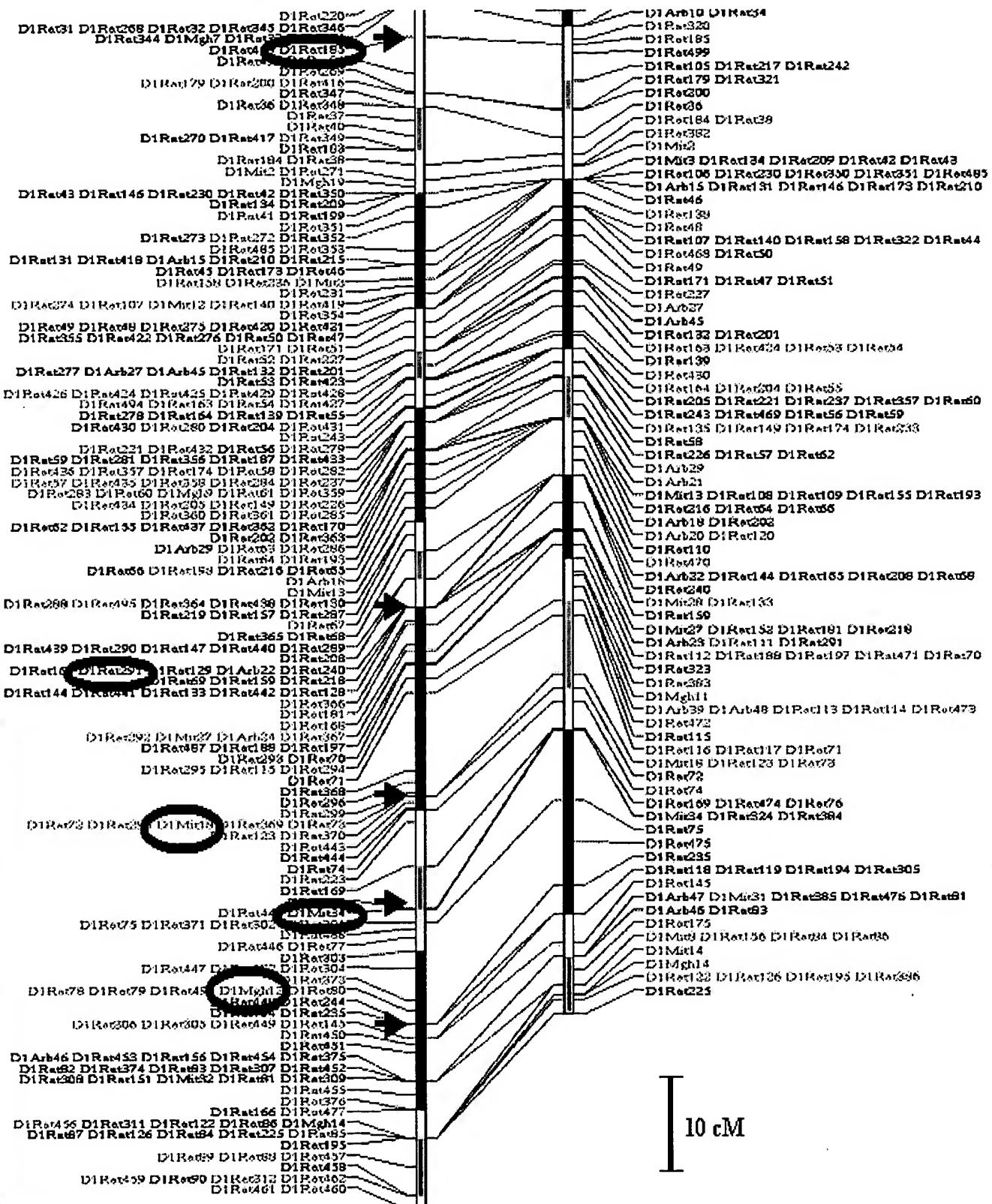

Figure 2

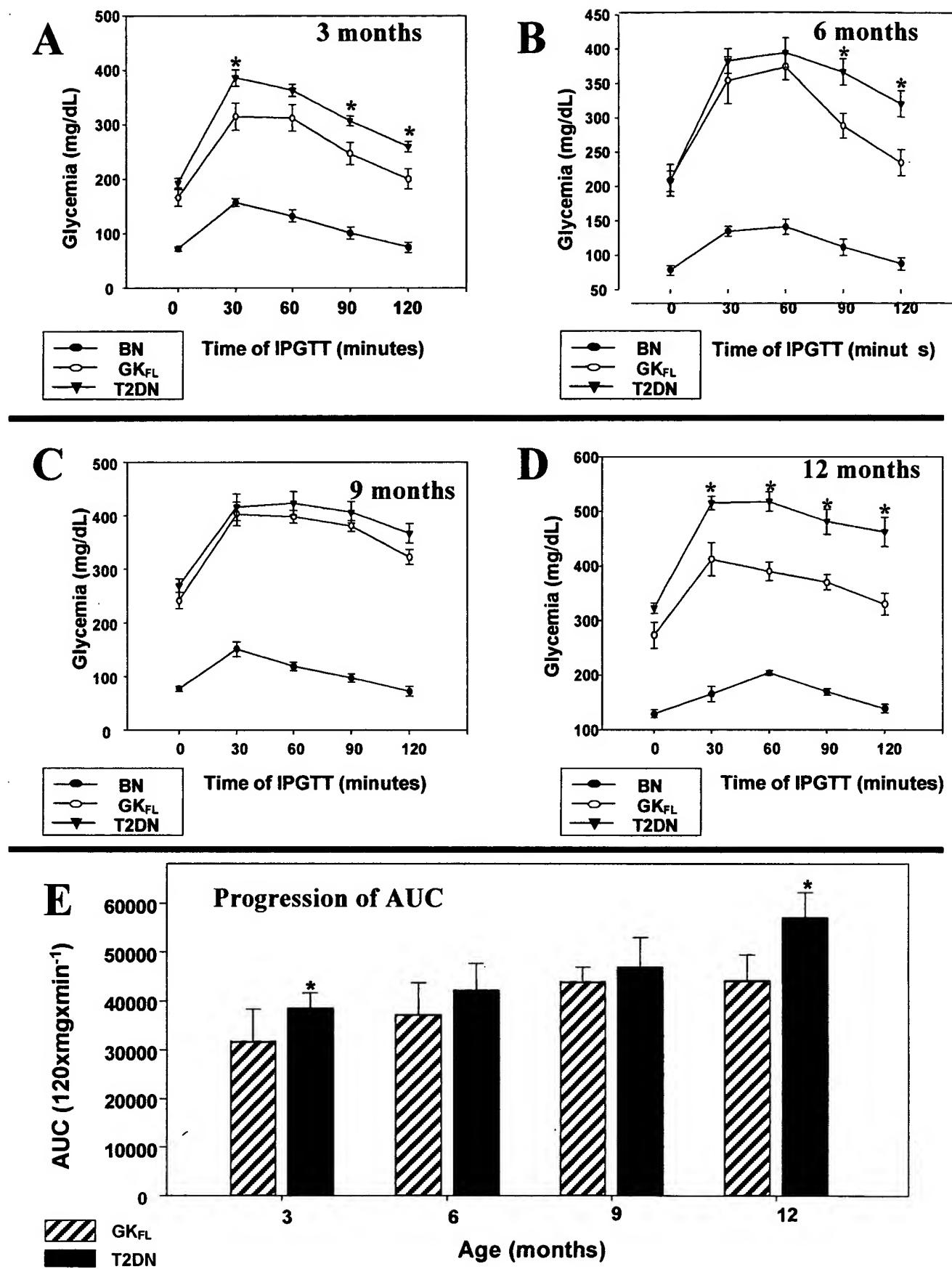

Figure 3

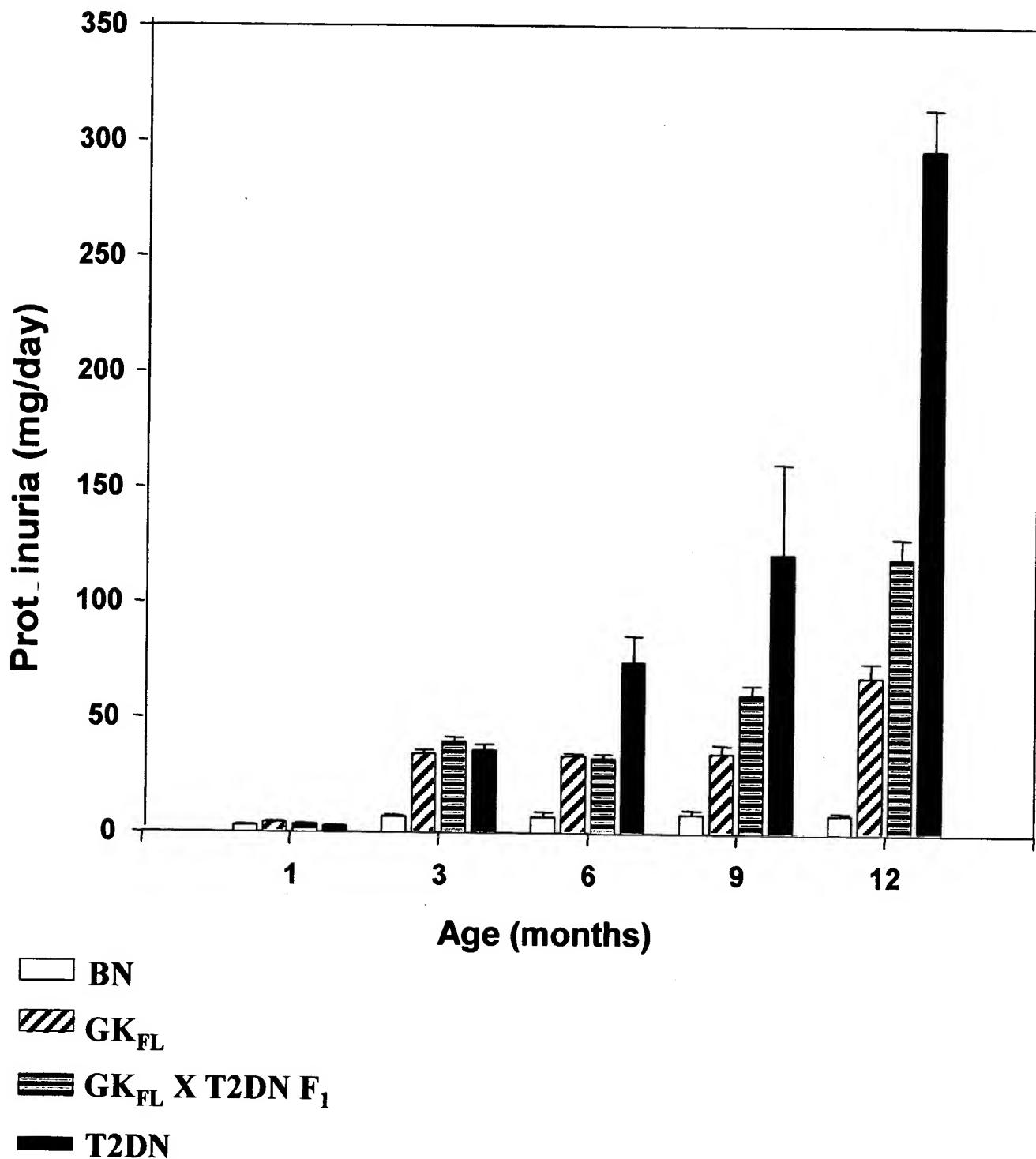

Figure 4

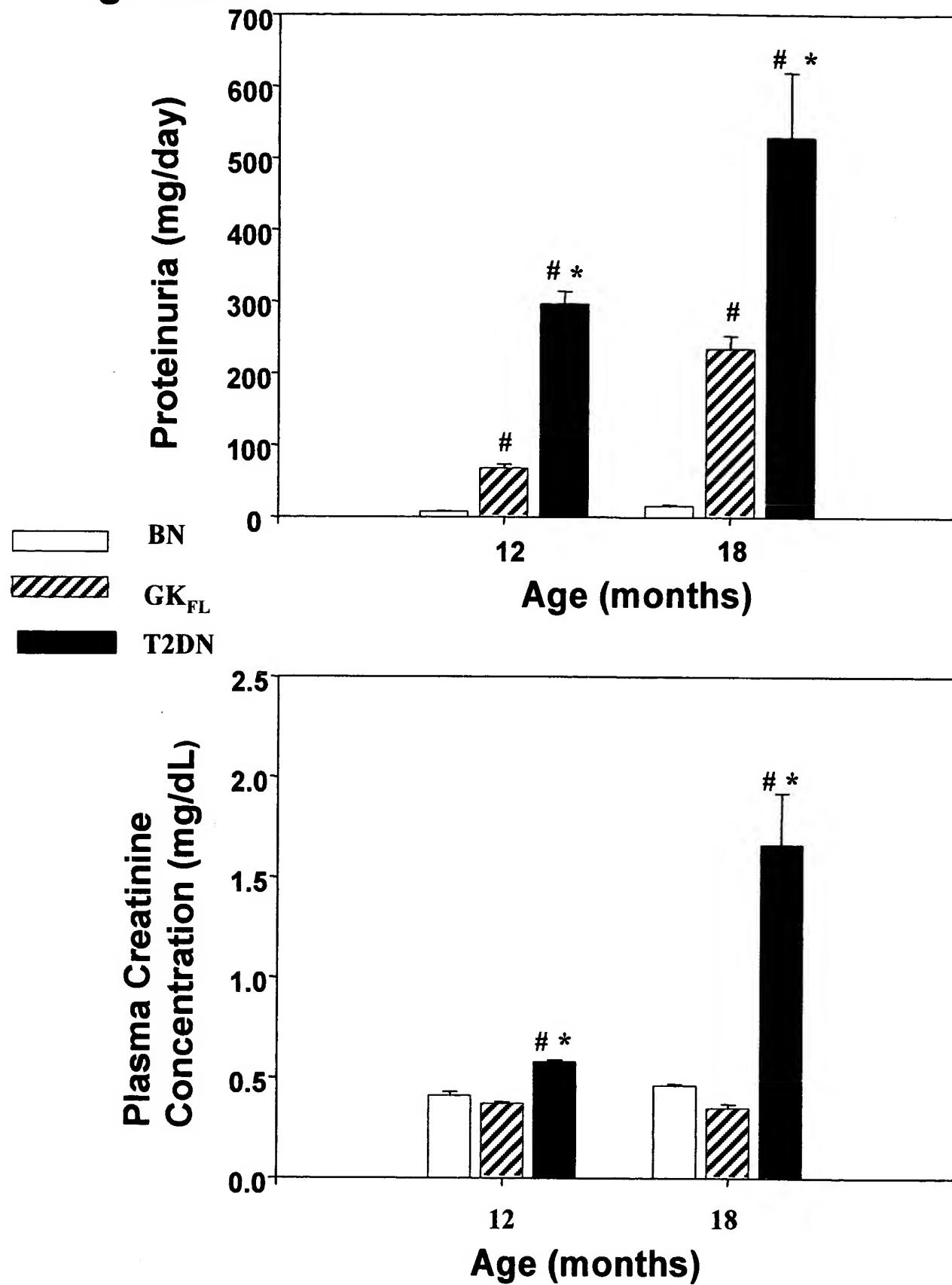

Figure 5

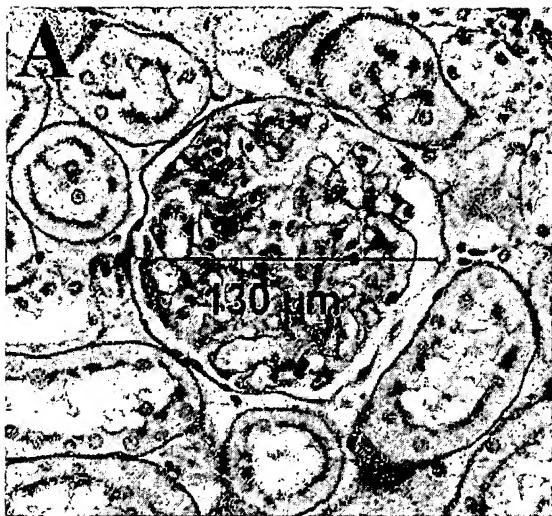

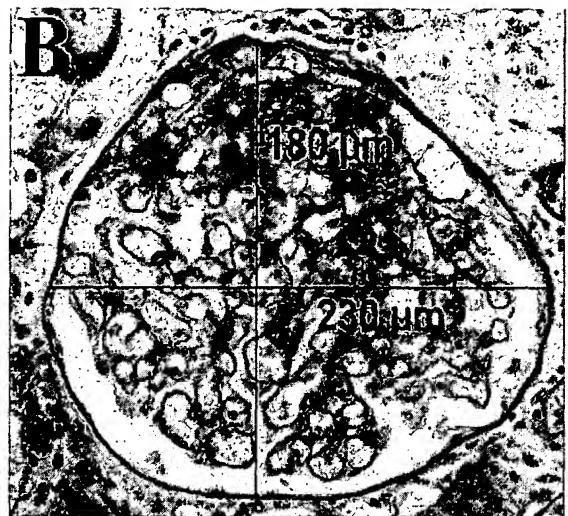

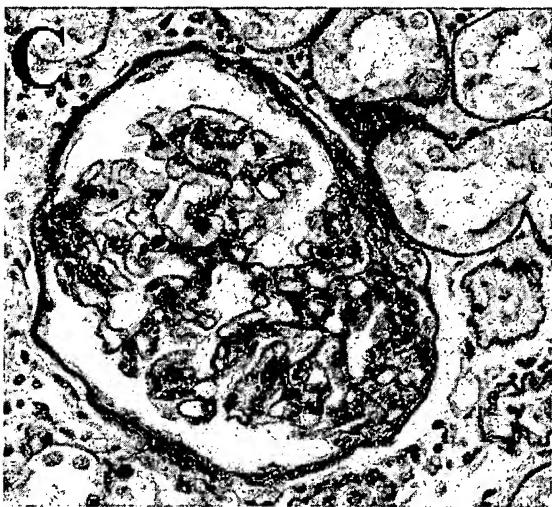

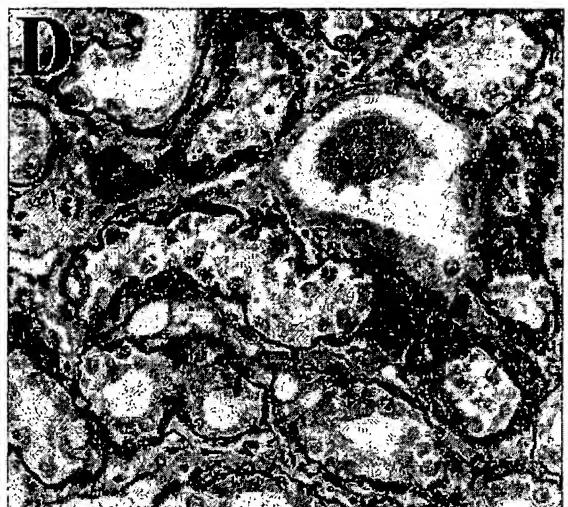

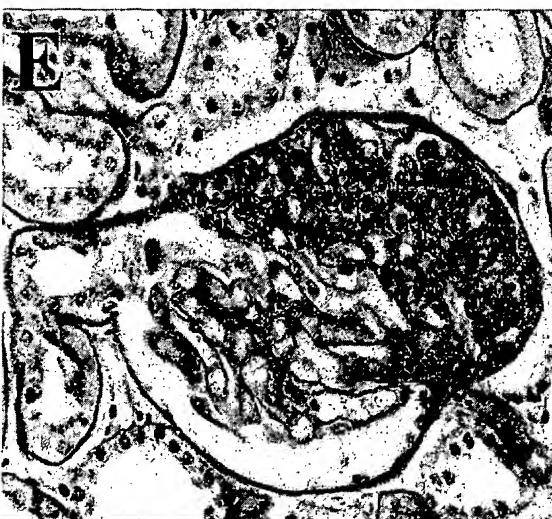

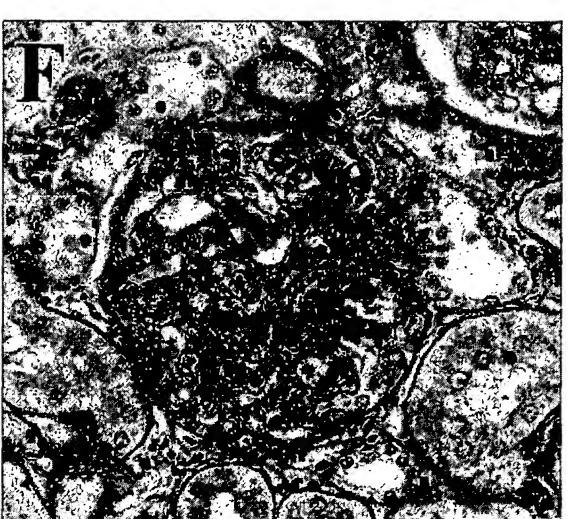

Figure 6

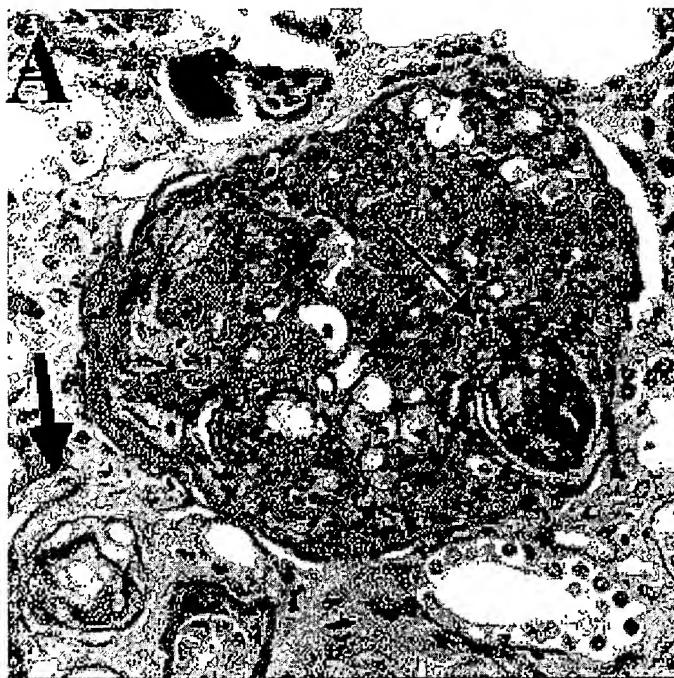

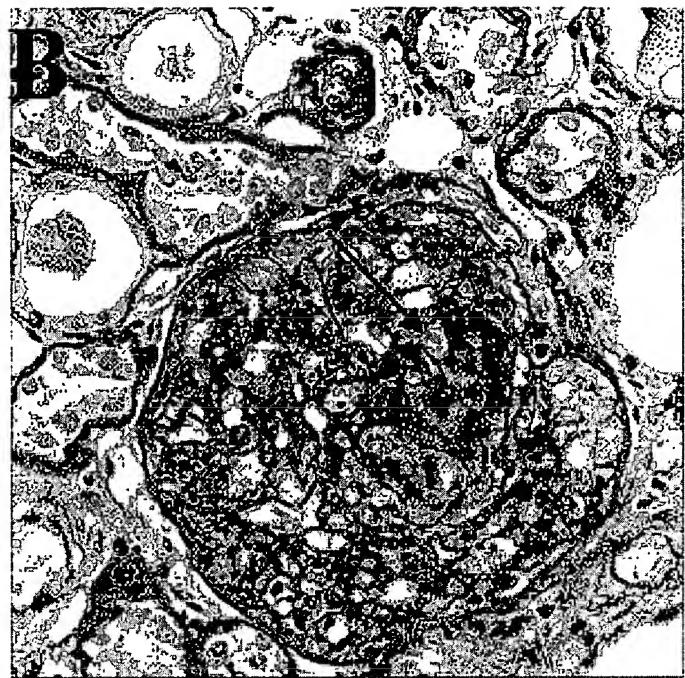

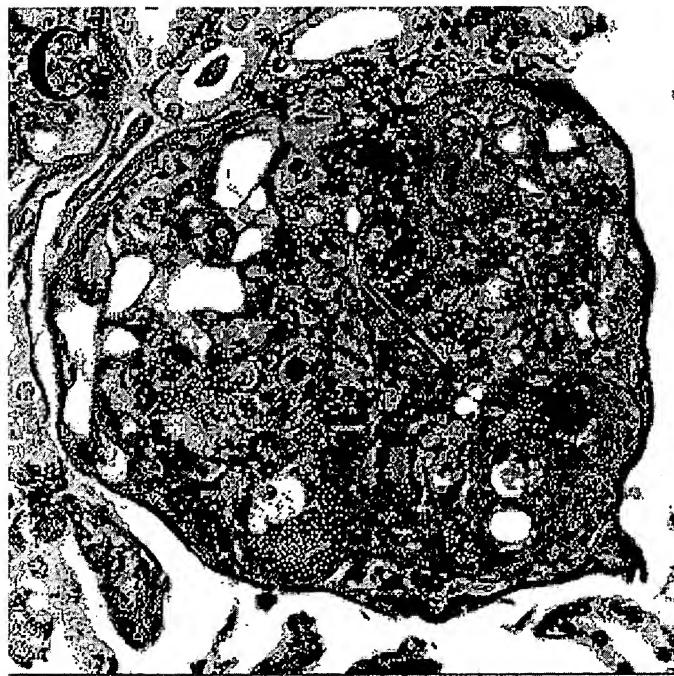

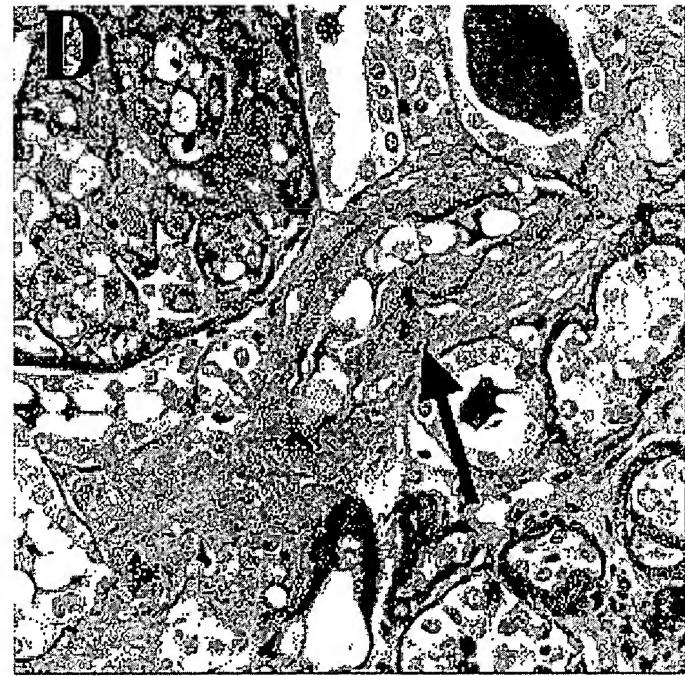

Figure 7: Kimmelsteil-Wilson Lesion in the Glomerulus of a 18 month old T2DNmimic rat.

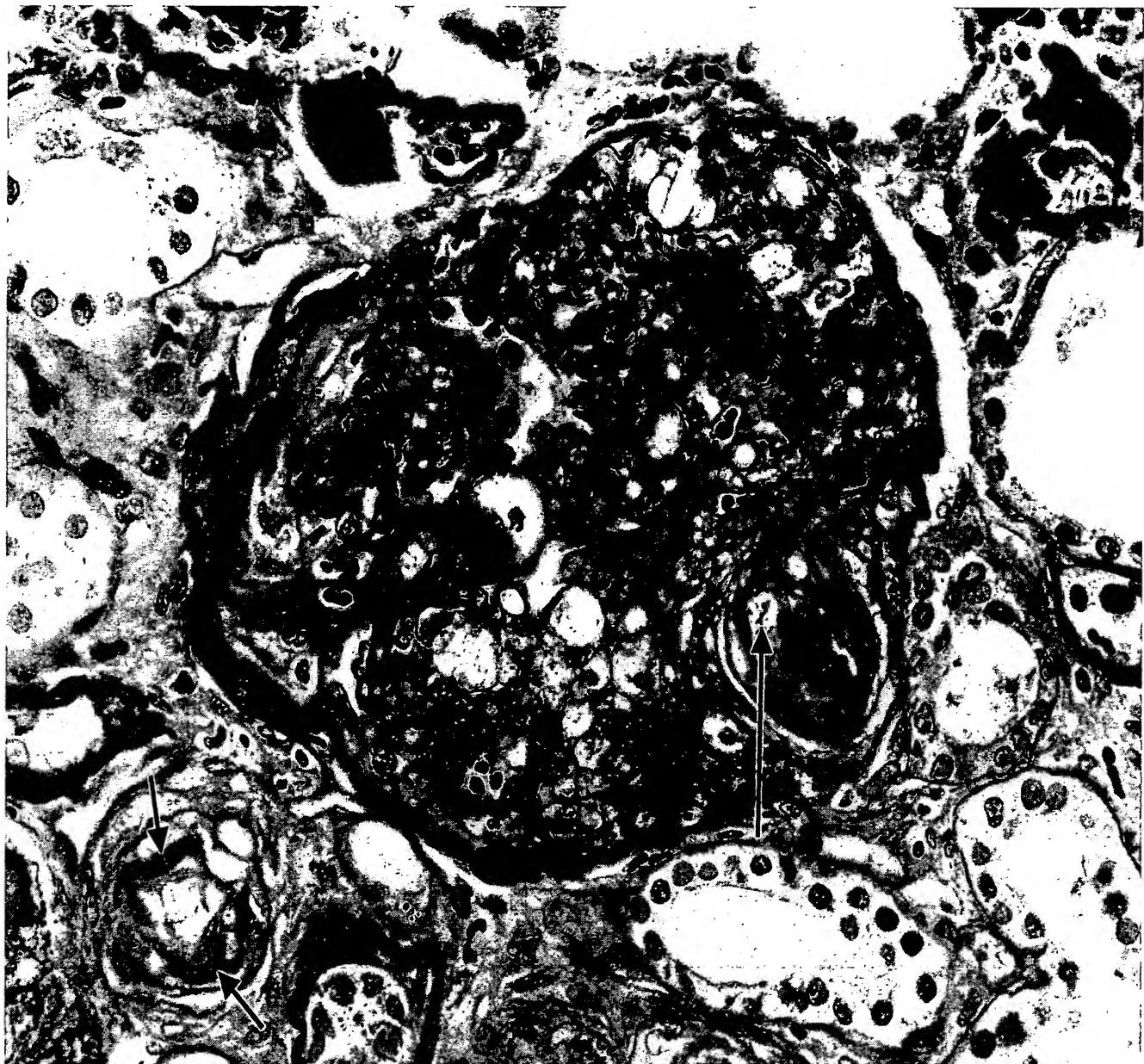

Figure 8: Lack of global glomerulosclerosis or appearance of Kimmelstein
Wilson Lesions in Glomeruli of GKFL rats

GKFL Rats 18 months



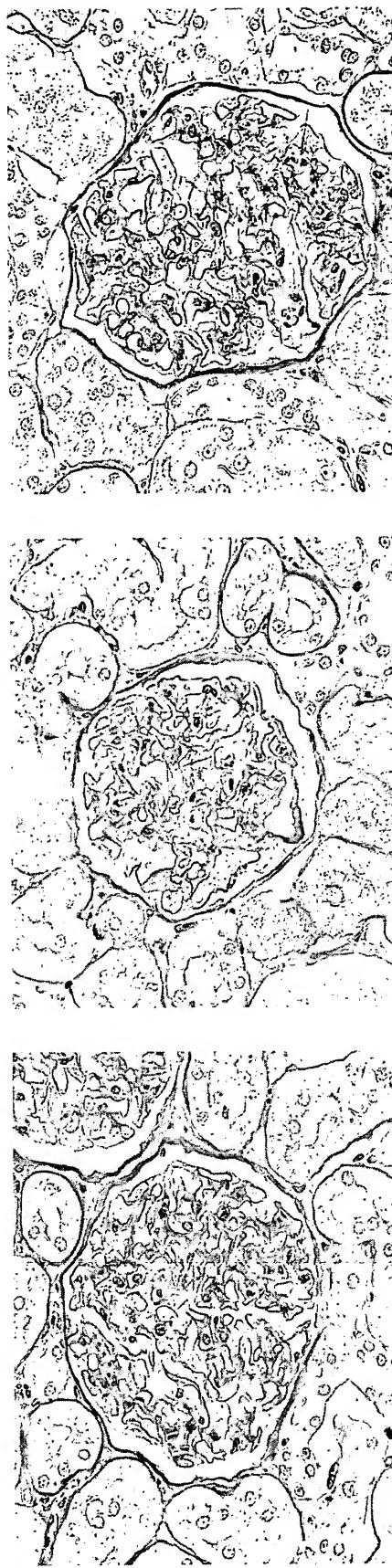

GKFL Rats 22 months



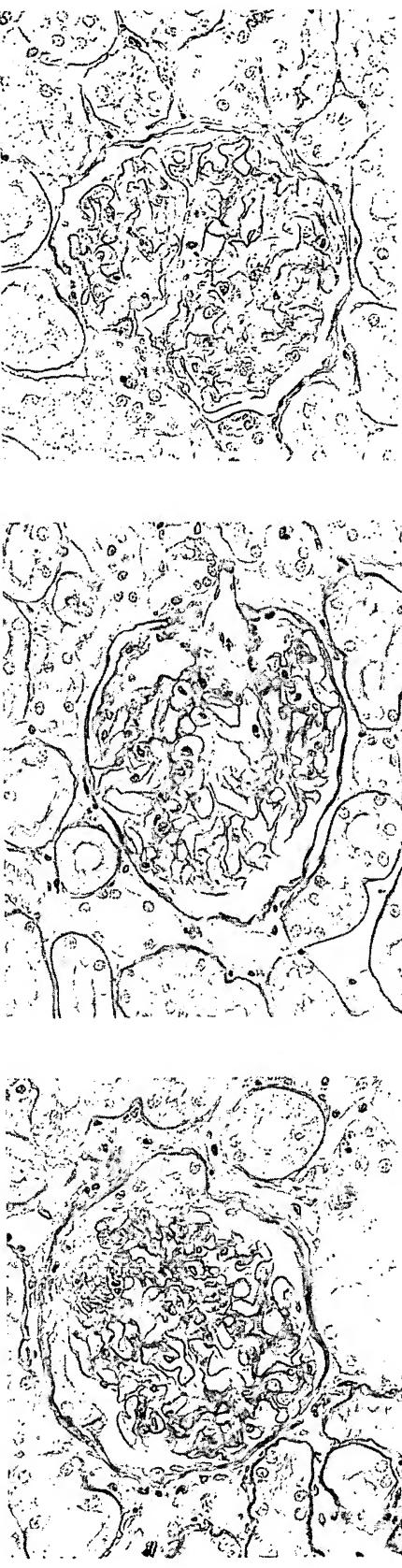

Figure 9

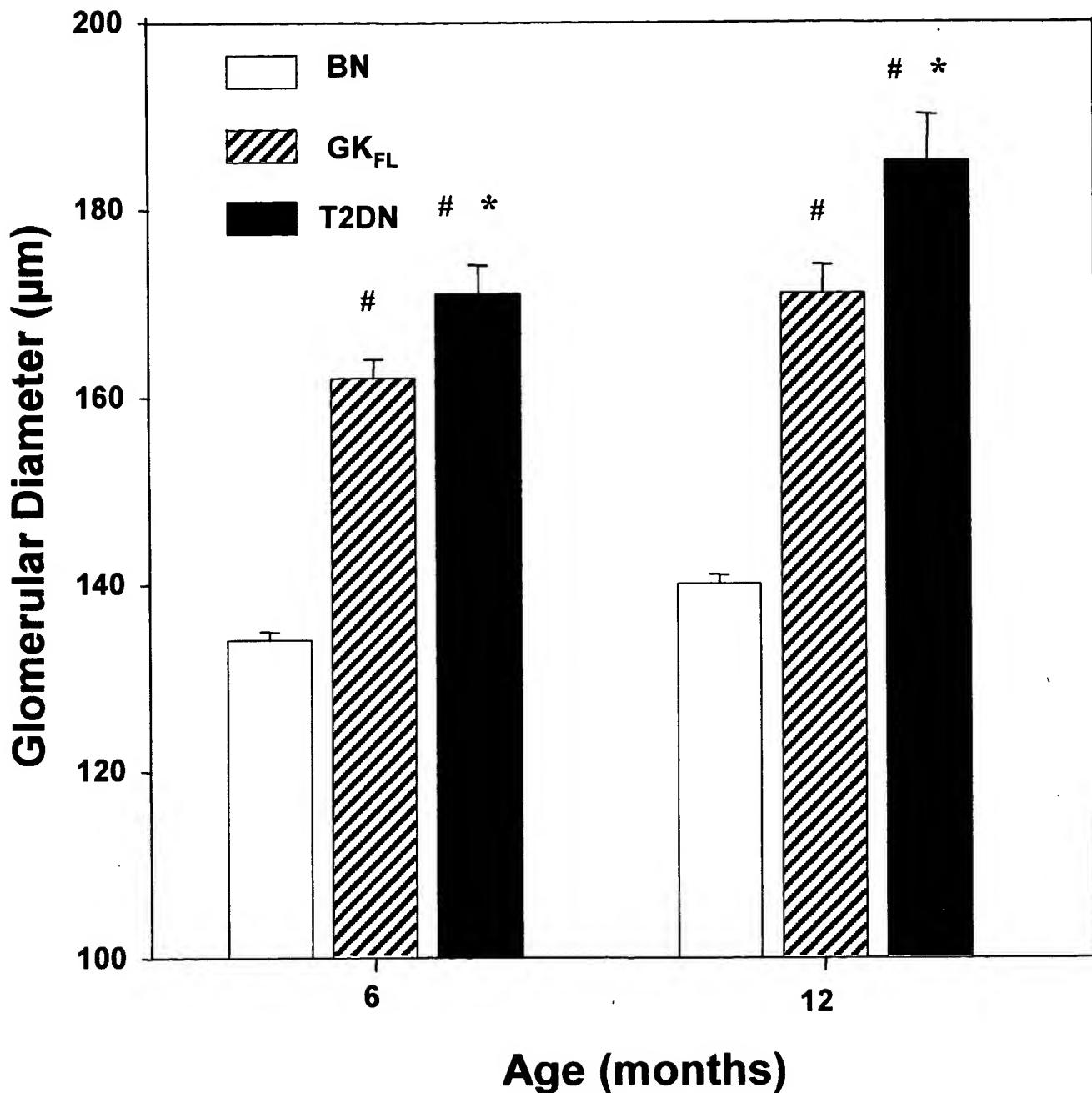

Figure 10

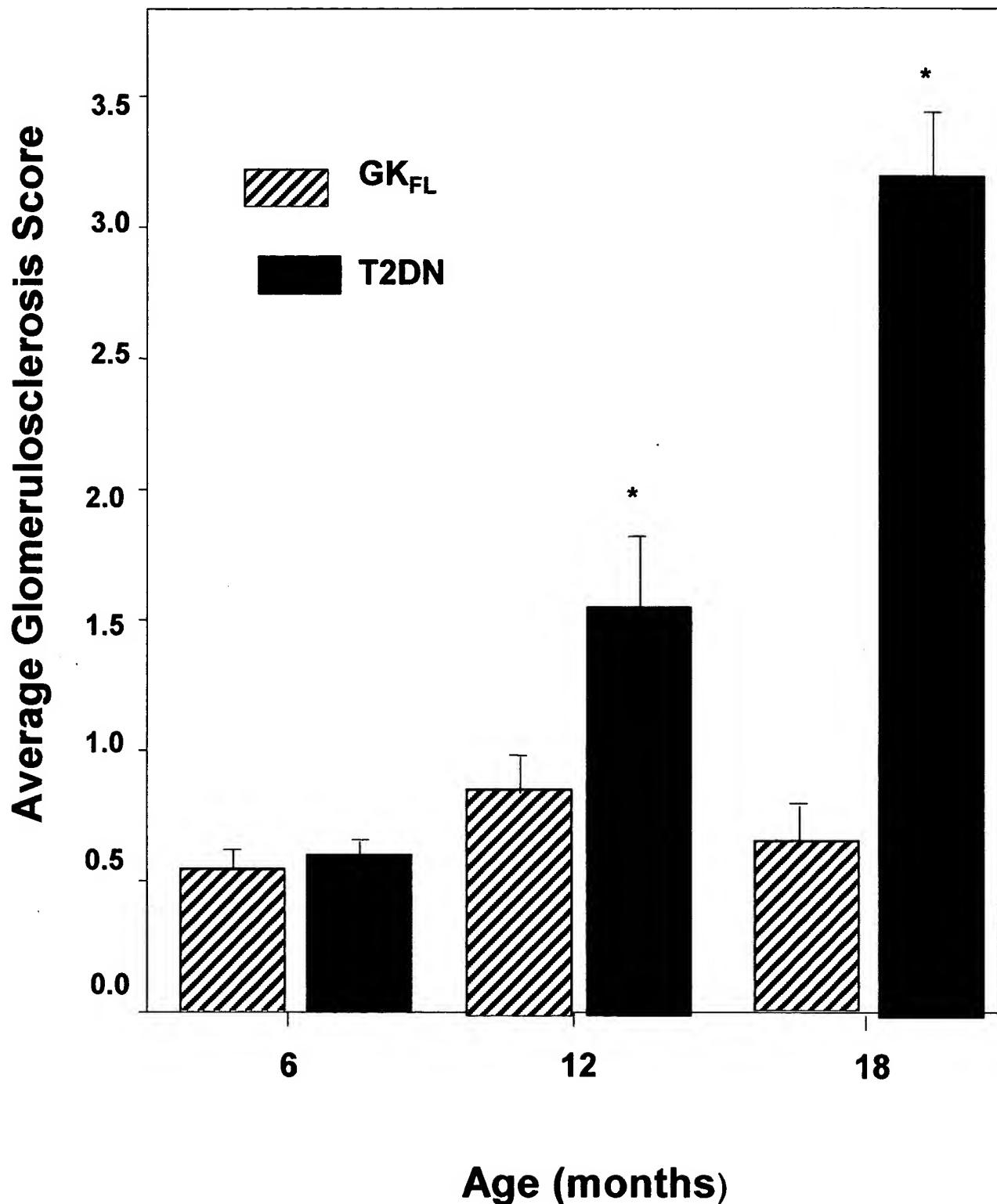

Figure 11

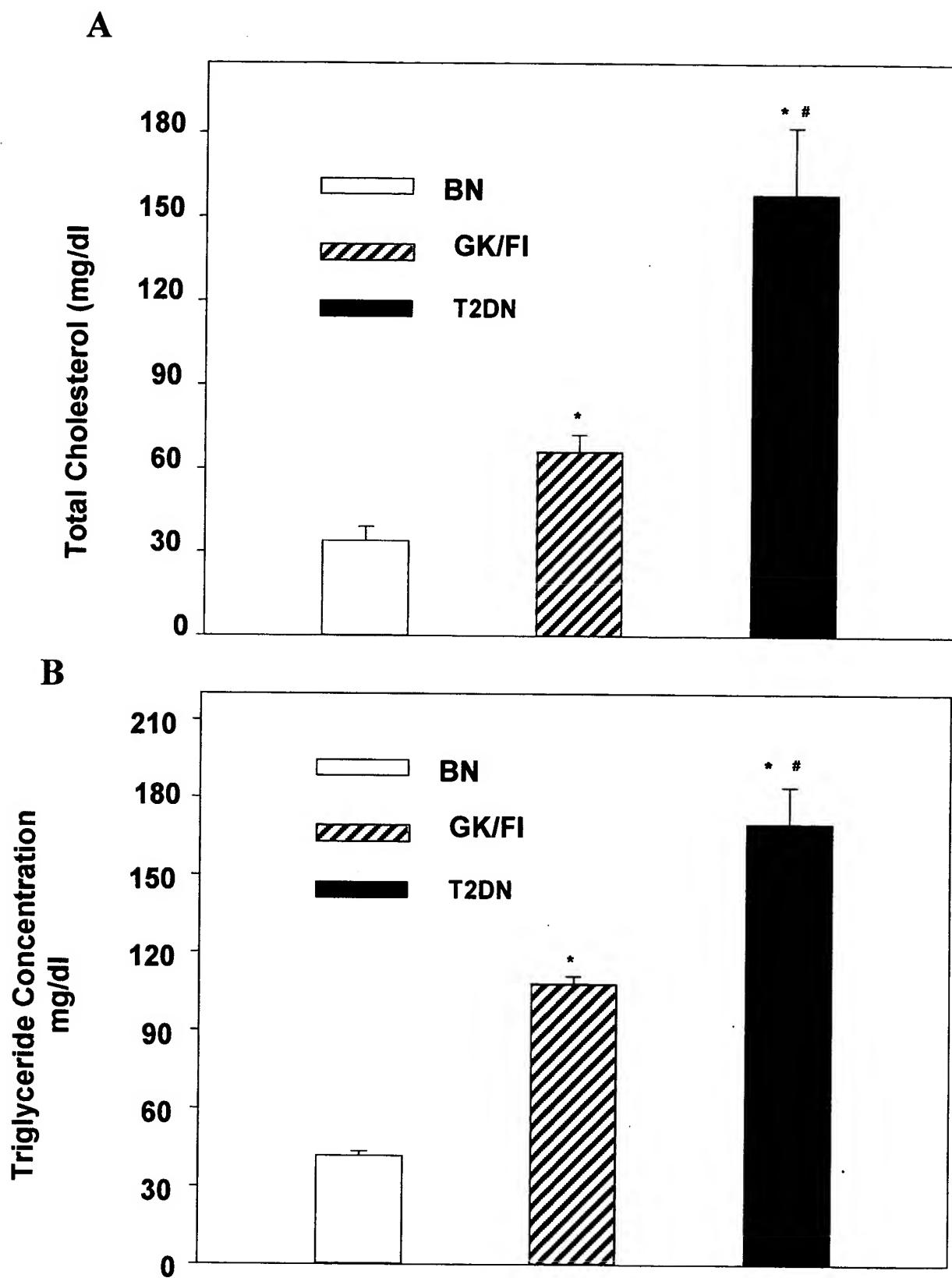

Figure 12

